Rural and Remote Health



The International Electronic Journal of Rural and Remote Health Research, Education, Practice and Polic

CLINICAL CASE REPORT

'A terrible dream' - case of idiopathic pituitary insufficiency presenting as prolonged delirium in a rural hospital

CD McAulay-Powell, ND Friedman

Barwon Health, Geelong, Victoria, Australia

Submitted: 29 January 2013; Revised: 16 August 2013; Accepted: 19 August 2013; Published: 8 October 2013

McAulay-Powell CD, Friedman ND

'A terrible dream' - case of idiopathic pituitary insufficiency presenting as prolonged delirium in a rural hospital Rural and Remote Health 13: 2515. (Online) 2013

Available: http://www.rrh.org.au

A B S T R A C T

Context: A 75-year-old female presented to a rural hospital with prolonged delirium, and the diagnosis was idiopathic pituitary insufficiency.

Issue: Delirium is a common medical presentation but diagnostic pathways can be challenging in rural practice. **Lesson learned:** Delirium can be reversible if a treatable aetiology is detected.

Key words: delirium, hypotension, idiopathic pituitary insufficiency, rural hospital, thyroid function.

Introduction

Delirium is common and its aetiology can be multifactorial. It is characterised by fluctuating behavioural disturbance, impaired cognitive function, reduced concentration, psychomotor changes, and disruption in sleep–wake cycles. Delirium is typically reversible once the causative factors are identified; however, it is often missed, resulting in increased morbidity and mortality^{1,2}.

Context

Index case

A 75-year-old female from the Atherton Tablelands in North Queensland was admitted to Mareeba Hospital with a 1month history of worsening confusion. (Mareeba Hospital is a 52-bed hospital servicing 20 000 people.) Her daughter reported the woman's increasing disorientation, weakness,

The International Electronic Journal of Rural and Remote Health Research, Education Practice and Policy

fatigue, decreased mobility and oral intake, with functional decline progressing such that the patient became bed-bound and reliant on her daughter for all activities of daily living. Prior to this sudden decline the patient was living independently.

Past medical and surgical history consisted of treated *Helicobactor pylori* infection, bilateral rotator cuff syndrome, neck of femur and vertebral osteoporotic fractures, laparoscopic cholecystectomy, depression, hearing impairment, oesophageal stricture managed with dilatation and resolved third cranial nerve palsy with normal CT brain, MRI brain and carotid Doppler.

Her only medication on admission was escitalopram 10 mg daily for depression and there was no history of alcohol consumption or smoking.

The physical examination did not reveal any focal cause of the patient's presenting symptoms. Vital signs were within normal limits. There were no focal neurological signs and the initial mini-mental state examination (MMSE) score was 7/30, indicative of severe cognitive impairment.

On admission a diagnosis of delirium and functional decline for investigation was made. Baseline blood tests and a septic screen were performed and broad-spectrum antibiotics administered.

The following day the patient remained delirious and severe hypotension (65/40 mmHg) developed. Other vital signs were normal. A repeat clinical examination remained unhelpful, and further history was unobtainable due to her ongoing confusion and little collateral history. The impression was delirium and hypotension with a provisional diagnosis of sepsis of unknown origin. Treatment with intravenous fluids and broad-spectrum intravenous antibiotics continued, with blood pressure responding well to fluid challenge.

Laboratory investigation results are presented in Table 1. A chest X-ray and brain CT were unremarkable. The ECG

showed a left bundle branch block. Serial blood cultures taken when the patient was not taking antibiotics were sterile.

Issue

Investigations revealed hyponatraemia, neutropaenia, eosinophilia and subclinical hypothyroidism in the setting of episodic hypotension, any one of which may have contributed to prolonged delirium¹.

The hypotensive episodes, neutropaenia and eosinophilia persisted despite antibiotics and a negative septic screen, including a negative stool examination. Low thyroidstimulating hormone (TSH), low/normal tri-iodothyronine (T_3) and normal thyroxine (T_4) with negative thyroid antibodies suggested subclinical hypothyroidism with possibly a central cause given the low TSH. The hyponatraemia in the setting of euvolaemia was thought to be secondary to escitalopram and hypothyroidism; however, it only partially resolved with cessation of escitalopram³. The low plasma sodium, low plasma osmolality, high urinary sodium and high urine osmolality were suggestive of syndrome of inappropriate antidiuretic hormone secretion (SIADH) and the sodium normalised with additional fluid restriction⁴. The MMSE improved from 7/30 to 22/30 with correction of the hyponatraemia, although some degree of cognitive impairment remained.

The sudden onset and rapid decline suggested a single diagnosis that amalgamated this range of medical findings. The provisional diagnosis unifying the findings in this case was adrenal insufficiency.

The features of hyponatraemia, neutropaenia, eosinophilia, hypotension and an SIADH-like picture observed in this case are described features of adrenal insufficiency⁵⁻⁷. Moreover, the low TSH is in keeping with underlying pituitary gland insufficiency^{5,7}.







The International Electronic Journal of Rural and Remote Health Research, Education Practice and Policy

Study	Result	Normal range
Electrolytes, renal and liver function		~
Sodium	127 mmol/L	135-145
Potassium	3.7 mmol/L	3.5-5.1
Chloride	94 mmol/L	100-110
Bicarbonate	29 mmol/L	22-32
Anion gap	4 mmol/L	4-13
Osmolality (calculated)	256 mmol/kg	275-295
Osmolality (measured)	259 mmol/kg	275-295
Urea	3.1 mmol/L	2.9-8.2
Creatinine	49 μmol/L	46–99
Urea/creatinine	64 mmol/L	40-100
GFR (estimated)	$>90 \text{ mL/min}/1.73 \text{ m}^2$	>60
Glucose	5.6 mmol/L	3.0-7.8
Protein (total)	58 g/L	60-83
Albumin	32 g/L	35-50
Globulin	26 g/L	25-45
Bilirubin (total)	10 µmol/L	<20
Bilirubin (conjugated)	<4 µmol/L	<4
ALP	50 IU/L	53-141
GGT	10 IU/L	<38
ALT	14 IU/L	<34
AST	27 IU/L	<31
Calcium	2.28 mmol/L	2.15-2.55
Corrected calcium	2.43 mmol/L	2.15-2.55
Phosphate	1.44 mmol/L	0.81-1.45
Magnesium	0.74 mmol/L	0.70-1.10
Full blood examination		
Haemoglobin	132 g/L	110-165
White cell count	$4.0 \times 10^{9}/L$	$3.5 - 11.0 \times 10^{9}$
Platelets	$295 \times 10^{9}/L$	$140-400 \times 10^{9}$
Haematocrit	0.4	0.34-0.47
Red cell count	$4.48 \times 10^{12}/L$	$3.40-5.20 \times 10^{12}$
MCV	88 fL	80-100
Neutrophils	$1.09 \times 10^{9}/L$	$2.00-8.00 \times 10^9$
Lymphocytes	$1.47 \times 10^{9}/L$	$1.00-4.00 \times 10^{9}$
	$0.56 \times 10^{9}/L$	$0.10-1.00 \times 10^{9}$
Monocytes		
Eosinophils	$0.78 \times 10^{9}/L$	$<0.40 \times 10^{9}$
Basophils	$0.10 \times 10^{9}/L$	$<0.20 \times 10^{9}$
Thyroid studies		
Free T ₄	8.3 pmol/L	7.0–17
Free T ₃	3.9 pmol/L	3.5-6.0
TSH	0.08 mIU/L	0.3-4.5
Anti-thyroid peroxidase Ab	8 IU/mL	<50
Anti-thyroglobulin Ab	23 IU/mL	<100
Urine studies (on admission)		
Leucocytes	$<10 \times 10^{6}/L$	$<10 \times 10^{6}$
Erythrocytes	$<10 \times 10^{6}/L$	$<10 \times 10^{6}$
Epithelials	$<10 \times 10^{6}/L$	$<10 \times 10^{6}$
Osmolality	728	_
Sodium	111	-
Potassium	34	-
Chloride	41	-
Creatinine	18.3	_

Table 1: Results of laboratory investigations into prolonged delirium

© CD McAulay-Powell, ND Friedman, 2013. A licence to publish this material has been given to James Cook University, http://www.rrh.org.au



The International Electronic Journal of Rural and Remote Health Research, Education Practice and Policy

Table 1: Cont'd

Study	Result	Normal range
Delirium screen test		
Syphilis (EIA) total Ab	Non-reactive	
Vitamin B ₁₂	>1120 pmol/L	133-680
Serum folate	19.1 nmol/L	>7.0
Urine studies (for UTI post-admission)		
Leucocytes	$150 \times 10^{6} / L$	$<10 \times 10^{6}$
Erythrocyte	$60 \times 10^{6} / L$	$<10 \times 10^{6}$
Epithelials	$<10 \times 10^{6}/L$	$<10 \times 10^{6}$
Microscopy	Bacteria 2+	
Culture	Enterococcus faecium (VRE)	
Comment	Phenotype consistent with	
	vancomycin B	
Sensitivities	Resistant to ampicillin,	
	vancomycin, nitrofurantoin;	
	sensitive to teicoplanin	
Early-morning cortisol		
Cortisol	20 nmol/L	Low result
ACTH	<10 ng/L	10-50
SST/cortisol		
0 minutes (ACTH <10 ng/L)	109 nmol/L	Low result
30 minutes	319 nmol/L	Low result
60 minutes	431 nmol/L	Normal result
Hormone blood tests		(Post-menopause)
Growth hormone	0.7 mIU/L	Normal result
IGF-1	12 nmol/L	6.0-40
FSH	1.2 IU/L	17-115
LH	0.2 IU/L	11-59
Prolactin	964 mIU/L	58-416
Oestradiol	<30 pmol/L	<100

Ab, antibodies; ACTH, adrenocorticotropic hormone; ALP, alkaline phosphatase; ALT, alanine aminotransferase; AST, aspartate aminotransferase; EIA, enzyme immunoassay; FHS, follicle-stimulating hormone; GFR, glomerular filtration rate; GGT, gamma glutamyl transferase; IGF, insulin-like growth factor; IU, international unit; LH, luteinising hormone; MCV, mean corpuscular volume; SST, short synacthen test; T_3 , tri-iodothyronine; T_4 , thyroxine; TSH, thyroid-stimulating hormone; UTI, urinary tract infection; VRE, vancomycin-resistant *Enterococcus*

The features of hyponatraemia, neutropaenia, eosinophilia, hypotension and an SIADH-like picture observed in this case are described features of adrenal insufficiency⁵⁻⁷. Moreover, the low TSH is in keeping with underlying pituitary gland insufficiency^{5,7}.

Adrenal insufficiency is a condition in which the lack of endogenous cortisol production by the adrenal glands is pathognomonic. Adrenal insufficiency can be due to pathologies at any level of the hypothalamic–pituitary– adrenal (HPA) axis. Diagnosis and the location of the pathology within the HPA axis depend upon the short synacthen test (SST). For the SST, a synthetic form of adrenocorticotropic hormone (ACTH) is administered and the peripheral blood is taken for cortisol samples at timed intervals to look for an adrenal response^{6,7}.

The evidence in this case suggested adrenal insufficiency potentially secondary to pituitary malfunction, so an earlymorning cortisol test and SST were arranged. Both the cranial nerve and visual field examinations were unremarkable despite the suspicion of pituitary disease.

The International Electronic Journal of Rural and Remote Health Research, Education Practice and Policy

Whilst awaiting the SST, the patient experienced a clinical deterioration with profound hypotension (65/30 mmHg) and fever. Given the clinical suspicion of adrenal insufficiency, these hypotensive episodes were now presumed to be caused by an Addisonian crisis.

Addisonian crisis is a well-documented complication of adrenal insufficiency, characterised by an insufficient endogenous steroid response to an acute illness, resulting in hypotensive shock^{6,7}. Steroids are the mainstay of therapy to prevent mortality and should not be delayed while awaiting diagnostic tests^{6,7}. Dexamethasone therapy can be considered in this pre-diagnostic phase because it does not interfere with the cortisol assays in the SST⁶.

The septic screen revealed a urinary tract infection secondary to vancomycin-resistant *Enterococcus* (VRE). Treatment with teicoplanin and intravenous fluids was initiated. Empiric dexamethasone was administered for presumed adrenal insufficiency prior to the SST then changed to hydrocortisone post-SST.

After hydrocortisone therapy the patient's improvement was dramatic. After 1 day of steroid therapy the patient's cognition had returned to her pre-morbid level, with an MMSE of 29/30. Clinically there was substantial improvement with the patient now awake, alert, orientated, with normal vital signs, and able to mobilise. Her first comment was, 'Where have I been? I feel like I've woken up from a terrible dream'.

The results of the SST confirmed the diagnosis of adrenal insufficiency (Table 1). The ACTH and cortisol were low prior to synacthen, with a substantial cortisol increase after delivery of synacthen, consistent with hypopituitarism⁵⁻⁷. This SST result combined with abnormalities in thyroid function implied that multiple pituitary hormones were affected. The remaining pituitary hormones were investigated (Table 1) and the patient was transferred to a tertiary facility for MRI brain and specialist endocrinology input.

The MRI brain revealed no pituitary adenoma (Fig1). Assessment of the results indicated that the adrenal, thyroid and gonadal axes were suppressed and the prolactin level was high. Vitamin D levels were also low.

The patient was transferred back to Mareeba Hospital for rehabilitation and was eventually discharged home at her premorbid state of living independently. Discharge medications were aspirin, calcium, vitamin D, hydrocortisone 10 mg mane/10 mg mid/4 mg nocte, and thyroxine 50 μ g mane.

At outpatient endocrine follow-up, the final diagnosis was idiopathic pituitary insufficiency with deficiencies in ACTH, TSH, luteinising hormone and follicle-stimulating hormone, but preservation of growth hormone (Table 1). The prolactin level was elevated but not consistent with prolactinoma⁸. The angiotensin-converting enzyme level and iron studies were normal indicating sarcoidosis and haemochromatosis were unlikely aetiologies⁹. Given the background of resolved but undiagnosed third cranial nerve palsy and now idiopathic pituitary insufficiency, an inflammatory condition such as histiocytosis may be considered⁹. However, confirmation of such a diagnosis would require a brain biopsy, the substantial risks of which were a considerable deterrent to all parties involved.

Lesson learned

Dangers of misdiagnosis

This case of prolonged delirium had a treatable aetiology of idiopathic pituitary insufficiency, which can be difficult to detect. It is important to consider reversible causes of cognitive impairment because misdiagnosis can lead to adverse outcomes and increased mortality. In this case, the patient was delirious and bed-bound, which may have culminated in her death or placement in a nursing home; however, the correct diagnosis and treatment of the underlying cause led to a full recovery.



The International Electronic Journal of Rural and Remote Health Research, Education Practice and Policy

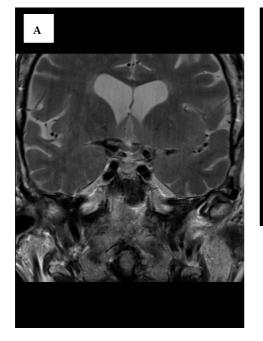

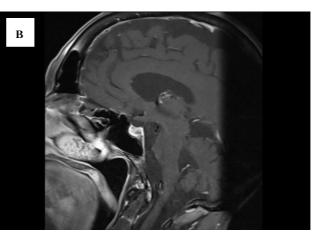

Figure 1: Coronal (a) and sagittal (b) MRI images of the patient's pituitary gland, indicating absence of pituitary adenoma.

Challenges of rural medicine

To optimise patient care rural doctors are required to continually extend their boundaries of practice. The disparity between the health status of rural and metropolitan Australians is well established^{10,11}. Specialist medicine can be limited in rural areas creating access issues and barriers to optimal health service delivery. Access and timely return of investigations in rural practice is challenging.

In this case the synacthen required a special order and the laboratory facilities were limited. These challenges put the onus back onto the rural generalist to practise closer to the line of specialist medicine, which can push the boundaries of their usual expertise^{10,11}. This case illustrates a significant clinical challenge to a rural medical practice that would qualify in urban areas for specialist inpatient management.

Conclusion

This report presents a case of prolonged delirium in a rural hospital, where a diagnosis of idiopathic pituitary insufficiency was made. Optimal management allowed the patient to 'wake up from a terrible dream'. This case is unique because it illustrates the adaptation of a rural hospital to optimally manage a complicated medical case, and it provides an insight into the barriers faced in rural internal medicine practice.

References

1. Inouye SK. Delirium in older persons. *New England Journal of Medicine* 2006; **354:** 1157-1165.

2. American Psychiatric Association. *Diagnostic and Statistical Manual*, 4th ed. Washington, DC: APA Press, 1994.

The International Electronic Journal of Rural and Remote Health Research, Education Practice and Policy

3. Adrogué HJ, Madias NE. Hyponatremia. New England Journal of Medicine 2000; 342: 1581-1589.

4. Ellison DH, Berl T. Clinical practice. The syndrome of inappropriate antidiuresis. *New England Journal of Medicine* 2007; **356:** 2064-2072.

5. Liamis G, Milionis HJ, Elisaf M. Endocrine disorders: causes of hyponatremia not to neglect. *Annals Of Medicine* 2011; **43(3)**: 179-187.

6. Zaloga GP, Marik P. Hypothalamic-pituitary-adrenal insufficiency. *Critical Care Clinics* 2001; **17(1):** 25-41.

7. Arlt W, Allolio B. Adrenal insufficiency. *Lancet* 2003;
361(9372): 1881-1893.

8. Melmed S, Casanueva FF, Hoffman AR, Kleinberg DL, Montori VM, Schlechte JA et al. Diagnosis and treatment of hyperprolactinemia: an Endocrine Society Clinical Practice Guideline. *Journal of Clinical Endocrinology & Metabolism* 2011; **96(2)**: 273-288.

9. Toogood AA. Hypopituitarism: clinical features, diagnosis, and management. *Endocrinology and Metabolism Clinics of North America* 2008; **37(1):** 235-261.

10. Bourke L, Sheridan C, Russell U, Jones G, DeWitt D, Liaw S. Developing a conceptual understanding of rural health practice. *Australian Journal of Rural Health* 2004; **12(5):** 181-186.

11. Smith J, Hays R. Is rural medicine a separate discipline? *Australian Journal of Rural Health* 2004; **12(2)**: 67-72.

